Quantitative measurement of attenuation coefficients of bladder biopsies using optical coherence tomography for grading urothelial carcinoma of the bladder

Evelyne C. C. Cauberg*

Academic Medical Center
Department of Urology
P. O. Box 22660
1100 DD Amsterdam, The Netherlands

Daniël M. de Bruin* Dirk J. Faber

Academic Medical Center
Department of Biomedical Engineering and Physics
P. O. Box 22660
1100 DD Amsterdam, The Netherlands

Theo M. de Reijke

Academic Medical Center
Department of Urology
P. O. Box 22660
1100 DD Amsterdam, The Netherlands

Mike Visser

Academic Medical Center Amsterdam Department of Pathology P. O. Box 22660 1100 DD Amsterdam, The Netherlands

Jean J. M. C. H. de la Rosette

Academic Medical Center Department of Urology P. O. Box 22660 1100 DD Amsterdam, The Netherlands

Ton G. van Leeuwen

University of Twente
MIRA Institute for Biomedical Technology and
Technical Medicine
Biomedical Photonic Imaging Group
P. O. Box 217,
7500 AE Enschede, The Netherlands
and
Academic Medical Center
Department of Biomedical Engineering and Physics
P. O. Box 22660
1100 DD Amsterdam, The Netherlands

Abstract. Real-time grading of bladder urothelial carcinoma (UC) is clinically important, but the current standard for grading (histopathology) cannot provide this information. Based on optical coherence tomography (OCT)-measured optical attenuation (μ_t) , the grade of bladder UC could potentially be assessed in real time. We evaluate ex vivo whether μ_t differs between different grades of UC and benign bladder tissue. Human bladder tissue specimens are examined ex vivo by 850-nm OCT using dynamic focusing. Three observers independently determine the μ_t from the OCT images, and three pathologists independently review the corresponding histology slides. For both methods, a consensus diagnosis is made. We include 76 OCT scans from 54 bladder samples obtained in 20 procedures on 18 patients. The median (interquartile range) μ_t of benign tissue is 5.75 mm $^{-1}$ (4.77 to 6.14) versus 5.52 mm $^{-1}$ (3.47 to 5.90), 4.85 mm $^{-1}$ (4.25 to 6.50), and 5.62 mm $^{-1}$ (5.01 to 6.29) for grade 1, 2, and 3 UC, respectively (p=0.732). Interobserver agreement of histopathology is "substantial" [Kappa 0.62, 95% confidence interval (IC) 0.54 to 0.70] compared to "almost perfect" [interclass correlation coefficient (ICC) 0.87, 95% CI 0.80 to 0.92] for OCT. Quantitative OCT analysis (by μ_t) does not detect morphological UC changes. This may be due to factors typical for an ex-vivo experimental setting. © 2010 Society of Photo-Optical Instrumentation Engineers. [DOI: 10.1117/1.3512206]

Keywords: urothelial carcinoma; bladder cancer; grading; histopathology; optical coherence tomography.

Paper 10225R received Apr. 28, 2010; revised manuscript received Aug. 28, 2010; accepted for publication Sep. 27, 2010; published online Dec. 15, 2010.

1 Introduction

The current standard for grading and staging of urothelial carcinoma (UC) of the bladder is histopathology: the pathologist's assessment of the bladder specimen obtained by transurethral resection or biopsies. However, various clinical scenarios would provided by histopathology. First, for instance, when a bladder tumor is treated by electric coagulation or laser ablation, no tissue is harvested, and thus the urologist has to rely on his/her estimation of the stage and grade of that tumor without histopathological confirmation. This estimation of grade or stage often is inaccurate. Second, and likewise, in many centers currently, patients with a history of low grade nonmuscle invasive bladder cancer (NMIBC) with small recurrent bladder

benefit from real-time endoscopic diagnosis, which cannot be

1083-3668/2010/15(6)/066013/6/\$25.00 © 2010 SPIE

Address all correspondence to: Evelyne C. C. Cauberg, Academic Medical Center, P. O. Box 22660, 1100 DD Amsterdam, The Netherlands. Tel: 31-20-5666004; Fax: 31-20-6919647. E-mail: e.c.cauberg@amc.uva.nl.

^{*}These authors contributed equally.

tumors are being followed-up by regular cystoscopy, instead of directly being treated by transurethral resection (i.e., no biopsy). ^{2,3} The possibility of determining grade or stage at the time of the cystoscopy would be very useful for both patient populations. A third example is a red lesion seen during cystoscopy, which can be either inflammation or carcinoma *in situ* (CIS). Currently, if the urine cytology is suspicious for bladder cancer, random and targeted biopsies need to be taken for these lesions to exclude CIS. This strategy leads to a significant proportion of unnecessary biopsies, which might be avoided by use of a reliable, real-time diagnostic technique.

Grade is an important prognostic factor in predicting the biological aggressiveness of papillary UC of the bladder. It is the most important factor for progression in the European Organization for Research and Treatment of Cancer risk tables.⁴ Therefore, grade has a strong impact on the clinical management of NMIBC patients.^{5,6} Grade is defined based on the degree of morphological changes in the bladder tissue. In normal tissue, the urothelium usually contains less than seven cell layers, has normal sized nuclei, and a well preserved polarity, whereas in papillary UC, the urothelium is broadened, shows higher mitotic activity, cytonuclear ratio is changed, and in high-grade tumors the polarity is also disturbed. The first three changes are more pronounced as the grade increases. Besides papillary UC with different grades, CIS is a high-grade flat lesion in which the urothelium is not per se broadened, shows high mitotic activity, severe disturbance in the cytonuclear ratio, and loss of polarity.

Optical coherence tomography (OCT) is a high-resolution, cross sectional imaging technique that was studied for real-time endoscopic detection of bladder cancer. 7-10 The reported diagnostic accuracy is relatively high, with a sensitivity of 84 to 100% and specificity of 78 to 89%. 9,11,12 For this, the OCT image is evaluated in a qualitative way (based on differences in grayscale levels and structural appearance), ¹⁰ which requires training and thus makes the diagnosis dependent on the skills of the observer. Assessment of the stage (i.e., the depth of tumor invasion into the different bladder tissue layers) of a bladder tumor by means of this method appears to be feasible, but grade is difficult to determine from the qualitative analysis of OCT images. However, by additional OCT data analysis, the optical properties of tissue can be quantified: from the intensity of detected light versus depth, the attenuation coefficient (μ_t) can be fitted using Beer's law. 13 This method has been applied in analyzing atherosclerotic plaque components, 14,15 and apoptosis and necrosis in human fibroblasts, 16 showing that OCT indeed is sensitive for changes in μ_t caused by morphological changes in tissue. Moreover, it has been demonstrated that the measured backscattering differs at various stages of tumor genesis (hyperplasia/dysplasia and neoplasia) in rat bladders. 17 We therefore hypothesize that μ_t measurement from OCT enables assessment of the grade of a bladder tumor. As a first step toward in-vivo diagnostic application, we tested this hypothesis ex vivo by evaluating whether the attenuation coefficient differed between benign bladder tissue and different grades of UC.

2 Materials and Methods

2.1 Tissue Samples and Tissue Handling

From August to December 2008, we conducted a prospective double-blinded *ex-vivo* study on consecutive patients with

single or multiple bladder tumors scheduled for transurethral resection (TUR), or patients with positive cytology and negative cystoscopy scheduled for bladder biopsies. The study was approved by the Institutional Review Board, Academic Medical Center, Amsterdam.

In the operation theater, representative bladder tissue samples from each tumor or suspicious lesion were put into separate numbered containers filled with isotonic saline. Within 1 to 3 h after surgery, examination with OCT was performed at the Department of Biomedical Engineering and Physics, Academic Medical Center, Amsterdam. Samples were measured with (what was considered to be) the luminal surface exposed and covered in saline to prevent dehydration. Directly thereafter, each sample underwent regular histological processing: formalin fixation was followed by paraffin embedding, cutting of sections of 4 μm thickness, and hematoxylin and eosin staining at the Department of Pathology, Academic Medical Center, Amsterdam.

2.2 Optical Coherence Tomography and Histopathology Analysis

The employed OCT system was a standard time-domain OCT system operating at 850 nm, using a moving reference arm and dynamic focusing in the sample arm. The axial and lateral resolutions of the system were 14 and 6 μ m measured in air, respectively. The measured signal-to-noise ratio (SNR) was 118 dB. We verified that the power coupled back from the reference arm was constant over the scan range. Dynamic focusing was achieved by translating the sample arm lens in depth during A-scan acquisition, resulting in one A-scan per second data acquisition time. From each biopsy, one investigator created one to four OCT B-scans that were stored on a hard disk to be analyzed at a later date.

Dynamic focusing allows precise measurements of the μ_t of weakly scattering media, as described by Faber et al., ¹³ because during the measurement, the positions of the coherence and confocal gates are matched. Using Beer's law, the detector current i_d of the system is described as

$$i_d \propto \left[\exp(-2\mu_t z)\right]^{\frac{1}{2}},$$

where 2z is the roundtrip path length of the light in the sample. The square root accounts for the fact that the detector current is proportional to the field returning from the sample, rather than intensity. The attenuation coefficient is then extracted from the OCT data by fitting Beer's law to the averaged A-scans from a selected region of interest in the OCT image using the Levenberg-Marquardt least squares minimization algorithm (~ 100 A-scans of 2048 points, 1.5-mm scan length) (Fig. 1). Prior to averaging and fitting, all A-scans in the region of interest are aligned. The standard deviation corresponding to the average A-scan is used for weighting in the fitting procedure in such a way that depths with large standard deviation contribute less to the minimization procedure.

The fit model features three parameters: an amplitude for scaling, the μ_t , and an offset, which is fixed at the mean noise level. An uncertainty estimate for the fitted μ_t is computed from the covariance matrix returned by the fitting algorithm and is specified as a 95% confidence interval (95% CI) of the fitted μ_t . The curve fit typically included \sim 1500 points.

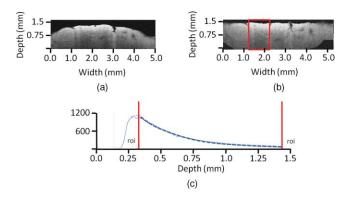

Fig. 1 Demonstration of the quantitative analysis of OCT data to obtain the μ_t . (a) The obtained OCT B-scan of a bladder tumor biopsy (pTa grade 3). (b) The aligned image with the region of interest (ROI) indicated by the boxed region. (c) The plot of the mean signal intensity versus depth of the selected ROI. The slope is fitted using Beer's law (μ_t indicated by dashed line).

The stored OCT B-scans were analyzed by three independent observers who were blinded for clinical information and histopathological diagnosis. After the individual review of the B-scans, the three observers together repeated the analysis of the B-scans to obtain a consensus μ_t of each scan. To this end, the B-scans were projected on a large screen. One observer aligned the image and selected the region of interest for fitting with the other two observers commenting to reach consensus.

In the case of multiple B-scans from one biopsy, the mean μ_t was calculated for both individual as well as for the consensus μ_t , with the corresponding 95% CI.

The histopathological diagnoses were made by three independent pathologists working in the same academic center. They classified each biopsy as normal/benign, UC grade 1, UC grade 2, or UC grade 3, while being blinded for clinical information and OCT results. Samples in which a definitive diagnosis was not possible (e.g., due to cauterization, desquamation, or insufficient size of the sample), were classified as nondiagnostic. It is well known that histopathological grading is a subjective method with a high interobserver variability reported in the literature (13 to 62%), ^{18–20} despite guidelines on the interpretation of slides and consensus on the definition of the different grades. ^{21,22} Therefore, we used a consensus diagnosis to optimize our reference standard. For this, the three pathologists reviewed the samples together on a multihead microscope to reach a consensus diagnosis, after individual review of the slides.

2.3 Statistical Analysis

Since sample sizes across the different pathological categories were unequal and data were not normally distributed, a difference in consensus μ_t between the various pathological categories was evaluated by means of a Kruskal-Wallis test. The samples qualified as nondiagnostic at the consensus review procedure of the pathologists were excluded from this analysis. The determined μ_t are presented as median and interquartile range (IQR).

Interobserver variability of histopathology and OCT was assessed by measuring agreement between the three pathologists and the three OCT observers, respectively. The interobserver variability of histopathology was assessed by calculating the

Fleiss generalized Kappa, an interobserver variability test for categorical data: both overall Kappa (Kappa for all pathological categories combined) and category Kappa (specific Kappa for each category). The interobserver variability of OCT analysis was assessed by calculating the intraclass correlation coefficient (ICC), an interobserver variability test for continuous data. For both outcomes (Kappa and ICC), the following interpretation of agreement better than expected by chance alone was used: fair 0.00 to 0.20, moderate 0.21 to 0.45, substantial 0.46 to 0.75, almost perfect 0.76 to 0.99, and perfect 1.00. Negative value indicates less than chance agreement.²³ Statistical analyses were performed in cooperation with the biostatistics department of our clinic, using the Statistical Package for Social Sciences, version 16.0 (SPSS, Chicago, Illinois). For all analyses, p < 0.05 was considered statistically significant.

3 Results

In total, 76 OCT scans from 54 bladder tissue samples obtained in 20 procedures on 18 patients were available for analysis. Demographic and pathological characteristics are summarized in Table 1.

The independent as well as consensus diagnosis of pathological grade of the samples is displayed in Table 2. Overall, 11 samples (20.4%) were classified as nondiagnostic by the pathologists' consensus review procedures and were excluded

Table 1 Demographic and pathological characteristics. TUR: transurethral resection of bladder tumor. Ta: noninvasive papillary tumors confined to urothelium. T1: tumors invading subepithelial connective tissue (lamina propria) but not muscularis propria. T2: tumors invading muscularis propria. Tis: carcinoma *in situ* (highly aggressive flat tumor).

0 , 00	
Patients	18
Gender (%)	
Male	14 (77.8)
Female	4 (22.2)
Mean age (range), yrs	73.0 (53.4 to 88.0)
Procedure (%)	
TUR	17 (83.3)
Bladder biopsies	3 (16.7)
Pathology – stage (%)	
Normal/benign	9 (16.7)
Та	20 (37.0)
T1	4 (7.4)
T2	5 (9.3)
Tis	3 (5.6)
Nondiagnostic	13 (24.1)

Table 2 P	athological	arade –	independent	and	consensus diagnosis.
Idble z r	ainoiogicai	PIACE -	maebenaem	and	CONSENSUS MAYDOSIS.

	Pathologist A N (%)	Pathologist B N (%)	Pathologist C N (%)	Consensus diagnosis N (%)
Normal/benign	7 (13.0)	6 (11.1)	11 (20.4)	9 (16.7)
Grade 1 UC	10 (18.5)	5 (9.3)	7 (13.0)	3 (5.6)
Grade 2 UC	7 (13.0)	13 (24.1)	9 (16.7)	14 (25.9)
Grade 3 UC	22 (40.7)	18 (33.3)	15 (27.8)	17 (31.5)
Nondiagnostic	8 (14.8)	12 (22.2)	12 (22.2)	11 (22.2)

for the Kruskal-Wallis analysis, while the remaining 43 samples (60 OCT scans, 16 patients, and 18 procedures) were included. The median 95% CI of the fitted μ_t (consensus review procedure) was 0.06 mm⁻¹ (IQR 0.04 to 0.10 mm⁻¹), indicating accurate fitting procedures. The median attenuation coefficient of normal/benign tissue was 5.75 mm⁻¹ (IQR 4.77 to 6.14 mm⁻¹) versus 5.52 mm⁻¹ (IQR 3.47 to 5.90 mm⁻¹), 4.85 mm⁻¹ (IQR 4.25 to 6.50 mm⁻¹) and 5.62 mm⁻¹ (IQR 5.01 to 6.29 mm⁻¹), for grade 1, 2, and 3 UC, respectively [H(3) = 1.29, p = 0.732] (Fig. 2).

The interobserver agreement on the OCT data, evaluated by intraclass correlation, was "almost perfect" (ICC 0.87, 95% CI 0.82 to 0.92, and p < 0.001). The overall agreement for histopathology, calculated by Fleiss-generalised Kappa, was "substantial" (Kappa 0.63, 95% CI 0.54 to 0.70,

and p < 0.001). The Kappa and corresponding pathologist's agreements for the different histopathological categories are summarized in Table 3.

4 Discussion

Although prior research¹⁷ showed a difference in backscattering (e.g., OCT signal amplitude) in an OCT image containing both a normal and hyperplastic region, and another image containing both a normal and neoplastic region, we could not demonstrate such a difference in the attenuation coefficient of bladder cancer tissue in this human *ex-vivo* study. Xie, Zeidel, and Pan assumed in their theoretical model that nuclei were the main source of scattering, and that nuclear morphological changes occurring in carcinogenesis (increased nuclearcytoplasm ratio, loss of

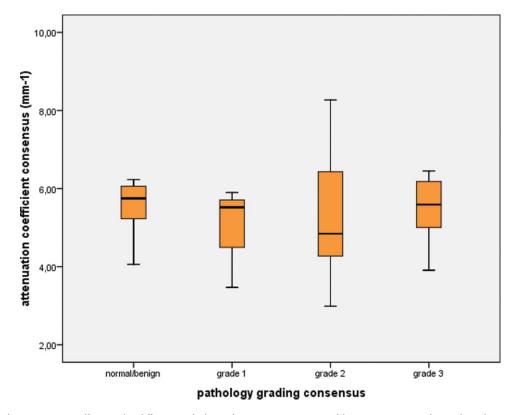

Fig. 2 Box plot of attenuation coefficients for different pathological categories. Horizontal lines represent median values, boxes indicate IQR, and error bars indicate range.

Table 3 Kappa and corresponding pathologist's agreement of the different pathological categories.

	Kappa (95% CI)	Interobserver
		agreement ²³
Normal/benign	0.61 (0.23 to 0.99)	Substantial
Grade 1 UC	0.26 (- 0.12 to 0.64)	Moderate
Grade 2 UC	0.50 (0.12 to 0.87)	Substantial
Grade 3 UC	0.75 (0.34 to 1.00)	Substantial
Nondiagnostic	0.84 (0.47 to 1.00)	Almost perfect

polarity) could be detected by OCT based on measured backscattering. With a controllable bladder tumor model in Fisher rats, they showed that the calculated backscattering increased less than 20% in hyperplastic lesions, but more than 60% for neoplastic lesions compared to normal urothelium. The backscattering change between hyperplastic and dysplastic lesions was insufficient to discriminate these stages. Note that changes in cellular morphology do not necessarily cause similar changes in μ_t and backscattering, because the former depends on the scattering phase function in the backscattering direction, which in turn is a strong function of particle size.

Several factors, some inherent to an ex-vivo experimental setting, might account for the lack of difference in μ_t between the different pathological types in the current study. First, bladder cancer is a morphologically heterogeneous disease, and different grades may exist within one tumor. 18,24 Though OCT and histopathology both result in cross sectional images of the sample, it is very difficult to obtain a histological section of 4 μ m thickness in a sample of 5×5 mm at the exact same point where the OCT imaging took place, even if imaged areas would have been marked with ink. This discrepancy in region of interest might therefore account for difficulties in correlation of the μ_t with pathological grade. Moreover, histopathological grading can be based on just a few altered cells in a specimen, whereas OCT analysis averages morphology over a complete OCT image. Second, the relatively low Kappa value of histopathology indicates that grading of (some of) the samples was not straightforward. Despite the fact that we used consensus histopathological diagnosis to optimize the reference standard, this subjective nature of histopathology might hamper correlation. It must be acknowledged that the OCT analysis also has a subjective element, i.e., the choice of the region of interest. Third, finding the right orientation of the biopsy (i.e., to identify the mucosal surface) can be difficult, especially in cold cup biopsies, which tend to be rather small (2×2 mm on average). For "warm" biopsies (biopsies obtained by resection), cauterization effects helped with the orientation, and the noncauterized side was regarded as the mucosal site. Nevertheless, this cauterization can induce changes in μ_t and also account for artifacts in the OCT data. Moreover, the optical properties of excised tissue can change from live tissue. Although we took care to image the biopsies as soon as possible after resection, our present protocol did not allow faster processing than within 1 to 3 h after the procedure. To minimize any changes in optical properties, the biopsies were kept in isotonic saline solution after resection and during OCT imaging. Furthermore, the samples were measured in a relaxed state and not stretched and pinned, which would better mimic the in-vivo situation in the human bladder. Hermes et al. conducted an ex-vivo study on qualitative analysis of OCT for bladder cancer, which enabled detailed tissue characterization, and they did measure the specimens under gentle tension by clamping them on cork.¹¹ Due to the small size of the specimens, this was not possible in the current study. In addition, we measured the samples at room temperature, and since the optical properties of tissue are temperature dependent,²⁵ this may also have influenced the μ_t in our study. However, the effect of temperature on μ_t is most prominent in tissue with high-lipid content,²⁶ thus in bladder tissue, this effect most probably will be minimal.

Our current protocol did not allow deliberately taking biopsies of normal tissue. Consequently, a paired comparison of μ_t of normal versus tumor tissue within individual patients (i.e., patients as their own control) was not possible. Nevertheless, for four patients, biopsies were taken that were classified as normal/benign and for which a biopsy classified as UC was also available. In a *post-hoc* test, we did compare the median μ_t of the normal sample with the median μ_t of the tumor sample (five samples in total for each group, data not shown). In one patient only, the tumor sample revealed a higher μ_t (6.70 mm⁻¹) than the normal sample (4.31 mm⁻¹). In the other three patients, the μ_t of the tumor sample was either equal to or lower than the μ_t of the normal tissue. However, sample size was too small to draw statistically sound conclusions.

In addition, we made a subanalysis on the 20 biopsies from tumors that were confined to the urothelium without invasion in the lamina propria or muscularis propria (pTa tumors). In these tumors, morphological changes occur solely in the most superficial layer of the bladder (i.e., urothelium). We assumed that measuring μ_t for the complete depth of the sample would be inaccurate for these tumors. Therefore, we only determined the μ_t from the most superficial layer identified in the B-scan. Within these 20 samples (three samples with grade 1, 13 with grade 2, and four with grade 3), no difference in median μ_t was found for the different grades (data not shown).

This study did confirm the high interobserver variability of histopathological grading. This was especially noticeable for grade-1 tumors, which is also acknowledged in the literature. Because of this well known interobserver variability, an objective assessment of grade would be desirable because of its importance for prognosis and thus management. We could demonstrate that the interobserver variability for OCT analysis was much lower than that of pathology.

Some of the factors that may (at least in part) account for the lack of differences in μ_t in our study, like orientation of the biopsies, cauterization effects, and the effect of tissue relaxation of the biopsies, are typical for an ex-vivo setting. Since these factors can be circumvented in an in-vivo approach using a cystoscopically guided fiber-based catheter to obtain the OCT data, further in-vivo investigation of our hypothesis is warranted.

4.1 *Significance of This Study*

Even though our hypothesis could not be confirmed, this study revealed a number of points that are worth stressing. Most importantly, the correlation of in-vivo measured μ_t in suspicious lesions with histopathology may be challenging because of the heterogeneity of bladder cancer and the (only) "substantial" agreement of the gold standard. Moreover, our study shows that the translation of theoretical considerations and controlled animal studies¹⁷ to a clinically realistic, heterogeneous patient population is far from straightforward. Finally, if an in-vivo study (which is about to start in our center) would show a positive outcome, we can conclude that our present study mostly reflects limitations due to ex-vivo circumstances, rather than limitations of OCT technology, which could be an important factor in future study designs.

5 Conclusion

We could not confirm our hypothesis that morphological changes occurring in malignant bladder tissue can be assessed in a quantitative way by determining the attenuation coefficient by OCT in this *ex-vivo* study. Because this lack of correlation may (at least in part) be due to environmental factors typical in an *ex-vivo* setting (orientation of the biopsy, cauterization effects, and relaxed bladder wall), further *in-vivo* testing is warranted.

Acknowledgments

We would like to thank J. von der Thüsen and B. Ramakers from the Department of Pathology, Academic Medical Center Amsterdam, for their efforts in analyzing the pathology slides. In addition, we would like to thank L. Dam for her assistance in OCT imaging, N. van Geloven for her assistance in statistical analysis, and M.J.C.van Gemert for his constructive review of the manuscript. Faber is funded by a personal grant in the "Vernieuwingsimpuls" program (AGT07544) by the Netherlands Organization of Scientific Research (NWO) and the Technology Foundation STW.

References

- S. J. Cina, J. I. Epstein, J. M. Endrizzi, W. J. Harmon, T. M. Seay, and M. P. Schoenberg, "Correlation of cystoscopic impression with histologic diagnosis of biopsy specimens of the bladder," *Hum. Pathol.* 32, 630–637 (2001).
- M. S. Soloway, "Expectant treatment of small, recurrent, low-grade, noninvasive tumors of the urinary bladder," *Urol. Oncol.* 24, 58–61 (2006)
- J. A. Witjes, D. O. Melissen, and L. A. Kiemeney, "Current practice in the management of superficial bladder cancer in the Netherlands and Belgian Flanders: a survey," *Eur. Urol.* 49, 478–484 (2006).
- R. J. Sylvester, A. P. van der Meijden, W. Oosterlinck, J. A. Witjes, C. Bouffioux, L. Denis, D. W. Newling, and K. Kurth, "Predicting recurrence and progression in individual patients with stage Ta T1 bladder cancer using EORTC risk tables: a combined analysis of 2596 patients from seven EORTC trials," *Eur. Urol.* 49, 466–475 (2006).
- M. Babjuk, W. Oosterlinck, R. Sylvester, E. Kaasinen, A. Bohle, and J. Palou-Redorta, "EAU guidelines on non-muscle-invasive urothelial carcinoma of the bladder," *Eur. Urol.* 54, 303–314 (2008).
- M. C. Hall, S. S. Chang, G. Dalbagni, R. S. Pruthi, J. D. Seigne, E. C. Skinner, J. S. Wolf, Jr., and P. F. Schellhammer, "Guideline for the management of nonmuscle invasive bladder cancer (stages Ta, T1, and Tis): 2007 update," *J. Urol.* 178, 2314–2330 (2007).

- G. J. Tearney, M. E. Brezinski, J. F. Southern, B. E. Bouma, S. A. Boppart, and J. G. Fujimoto, "Optical biopsy in human urologic tissue using optical coherence tomography," *J. Urol.* 157, 1915–1919 (1997).
- A. Sergeev, V. Gelikonov, G. Gelikonov, F. Feldchtein, R. Kuranov, N. Gladkova, N. Shakhova, L. Snopova, A. Shakhov, I. Kuznetzova, A. Denisenko, V. Pochinko, Y. Chumakov, and O. Streltzova, "In vivo endoscopic OCT imaging of precancer and cancer states of human mucosa," Opt. Express 1, 432–440 (1997).
- S. P. Lerner, A. C. Goh, N. J. Tresser, and S. S. Shen, "Optical coherence tomography as an adjunct to white light cystoscopy for intravesical realtime imaging and staging of bladder cancer," *Urol.* 72, 133–137 (2008).
- Z. Wang, C. S. Lee, W. C. Waltzer, J. Liu, H. Xie, Z. Yuan, and Y. Pan, "In vivo bladder imaging with microelectromechanical-systems-based endoscopic spectral domain optical coherence tomography," *J. Biomed.* Opt. 12, 034009 (2007).
- B. Hermes, F. Spoler, A. Naami, J. Bornemann, M. Forst, J. Grosse, G. Jakse, and R. Knuchel, "Visualization of the basement membrane zone of the bladder by optical coherence tomography: feasibility of noninvasive evaluation of tumor invasion," *Urol.* 72, 677–681 (2008).
- M. J. Manyak, N. D. Gladkova, J. H. Makari, A. M. Schwartz, E. V. Zagaynova, L. Zolfaghari, J. M. Zara, R. Iksanov, and F. I. Feldchtein, "Evaluation of superficial bladder transitional-cell carcinoma by optical coherence tomography," *J. Endourol.* 19, 570–574 (2005).
- D. J. Faber, F. J. van der Meer, M. C. G. Aalders, and T. G. van Leeuwen, "Quantitative measurement of attenuation coefficients of weakly scattering media using optical coherence tomography," *Opt. Express* 12, 4353–4365 (2004).
- F. J. van der Meer, D. J. Faber, J. Perree, G. Pasterkamp, S. D. Baraznji, and T. G. van Leeuwen, "Quantitative optical coherence tomography of arterial wall components," *Lasers Med. Sci.* 20, 45–51 (2005).
- C. Xu, J. M. Schmitt, S. G. Carlier, and R. Virmani, "Characterization of atherosclerosis plaques by measuring both backscattering and attenuation coefficients in optical coherence tomography," *J. Biomed Opt.* 13, 034003 (2008).
- F. J. van der Meer, D. J. Faber, M. C. Aalders, A. A. Poot, I. Vermes, and T. G. van Leeuwen, "Apoptosis- and necrosis-induced changes in light attenuation measured by optical coherence tomography," *Lasers Med. Sci.* 25, 259–267 (2010).
- T. Xie, M. Zeidel, and Y. Pan, "Detection of tumorigenesis in urinary bladder with optical coherence tomography: optical characterization of morphological changes," *Opt. Express* 10, 1431–1443 (2002).
- R. Engers, "Reproducibility and reliability of tumor grading in urological neoplasms," World J. Urol. 25, 595

 –605 (2007).
- M. May, S. Brookman-Amissah, J. Roigas, A. Hartmann, S. Storkel, G. Kristiansen, C. Gilfrich, R. Borchardt, B. Hoschke, O. Kaufmann, and S. Gunia, "Prognostic accuracy of individual uropathologists in noninvasive urinary bladder carcinoma: a multicentre study comparing the 1973 and 2004 World Health Organisation classifications," *Eur. Urol.* PMID: 19346063 [Epub] (2009).
- W. M. Murphy, K. Takezawa, and N. A. Maruniak, "Interobserver discrepancy using the 1998 World Health Organization/International Society of Urologic Pathology classification of urothelial neoplasms: practical choices for patient care," J. Urol. 168, 968–972 (2002).
- F. Mostofi, L. H. Sobin, and H. Torloni, "Histological typing of urinary bladder tumors," *International Classification of Tumors*, 19th World Health Organization, Genova, Switzerland (1973).
- G. Sauter, F. Algaba, and M. Amin, "Tumors of the urinary system: non-invasive urothelial neoplasias," in WHO Classification of Tumors of the Urinary System and Male Genital Organs, IARCC Press, Lyon, France (2004).
- S. R. Munoz and S. I. Bangdiwala, "Interpretation of Kappa and B statistics measures of agreement," J. Appl. Stat. 24, 105–111 (1997).
- L. Cheng, R. M. Neumann, A. Nehra, B. E. Spotts, A. L. Weaver, and D. G. Bostwick, "Cancer heterogeneity and its biologic implications in the grading of urothelial carcinoma," *Cancer* 88, 1663–1670 (2000).
- J. W. Pickering, S. Bosman, P. Posthumus, P. Blokland, J. F. Beek, and M. J. van Gemert, "Changes in the optical properties (at 632.8 nm) of slowly heated myocardium," *Appl. Opt.* 32, 367–371 (1993).
- F. J. van der Meer, D. J. Faber, I. Cilesiz, M. J. van Gemert, and T. G. van Leeuwen, "Temperature-dependent optical properties of individual vascular wall components measured by optical coherence tomography," J. Biomed. Opt. 11, 041120 (2006).